

IMMEDIATE IMPLANT CASE STUDY



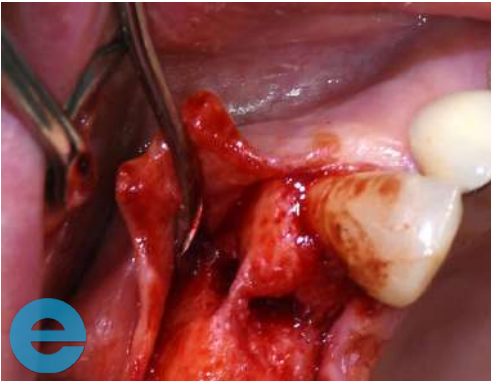

1. Bone defect with fenestration after extraction.



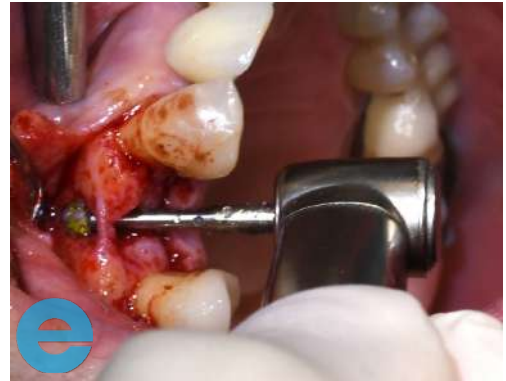

2. Complete removal of granulation tissue with EthOss® Degrantation Burs.



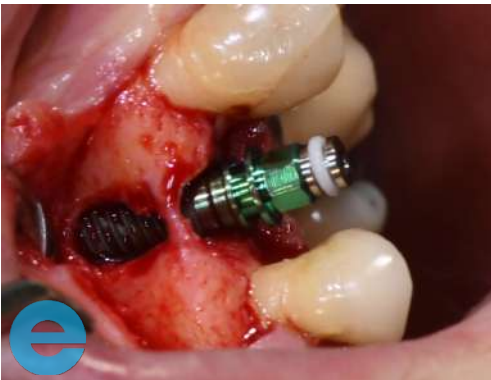

3. Implant with mount, bone defect visible.



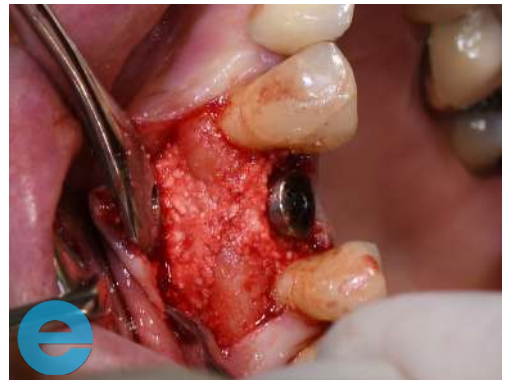

4. Bone defect filled (and modelled) with EthOss®.



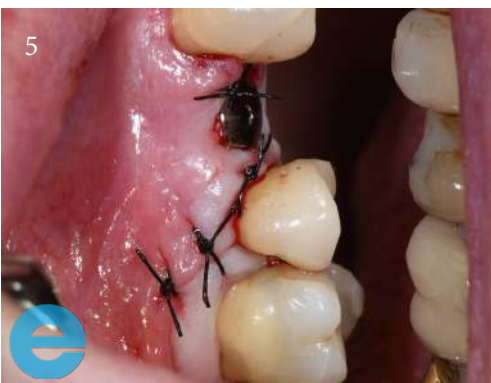

5. Closure with single sutures.



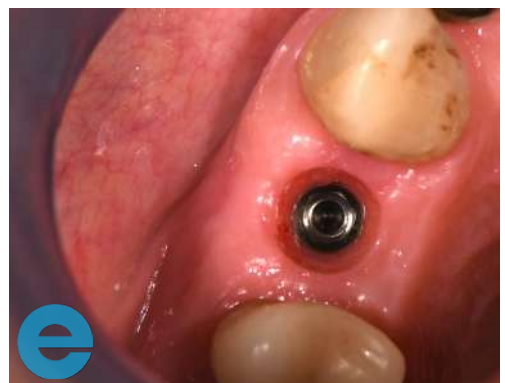

6. Soft tissue healing 16 weeks following graft procedure.

IMMEDIATE IMPLANT CASE STUDY



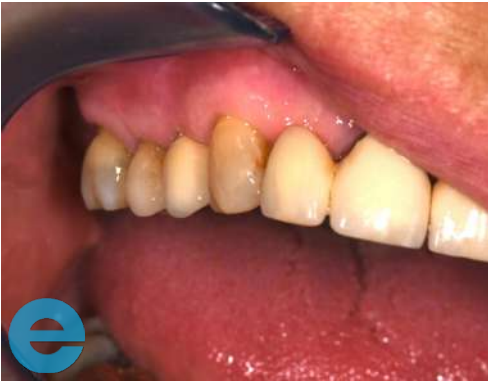

7. Final result at 16 weeks.



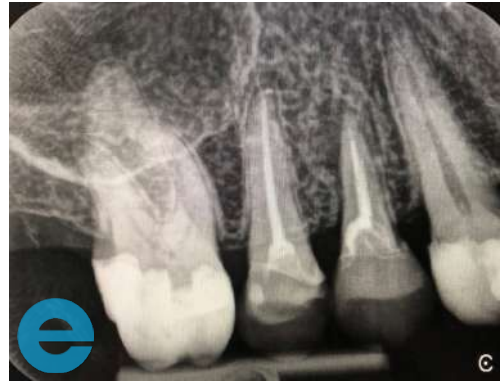

8. Initial x-ray - tooth 14 periapical lesion.



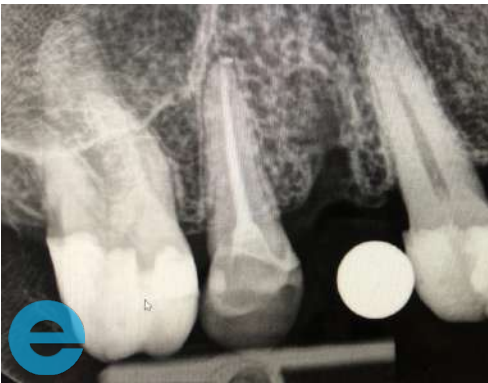

9. X-ray immediately after extraction with reference ball.



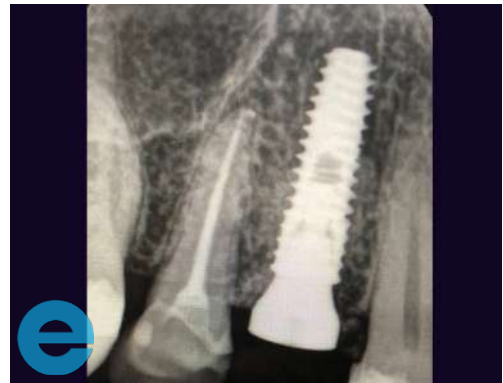

10. X-ray at implant placement.



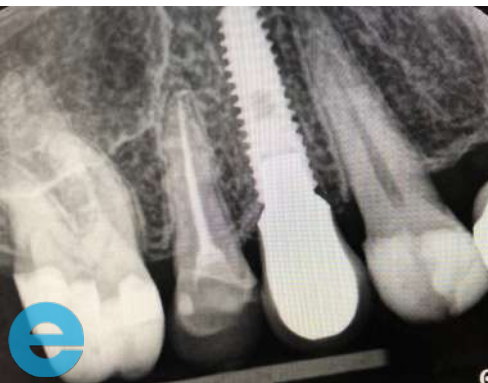

11. X ray after 16 weeks showing stable bone.



GROW STRONGER

USEFUL RESOURCES

RECOMMENDED CLINICAL PROTOCOL

Clinical study showcasing recommended clinical protocol for EthOss

Download

SURGICAL GUIDELINES

The official recommended guide on how to use EthOss

Download

HOW TO MIX ETHOSS

Explainer video

Watch