



1. 3 weeks post extraction healing, bone and profile loss.

## UPPER LEFT 4 CASE STUDY

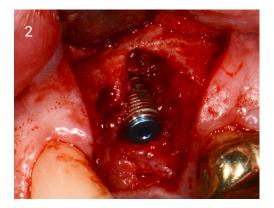

2. Implant placed. Osstell reading taken at placement: 51 ISQ.

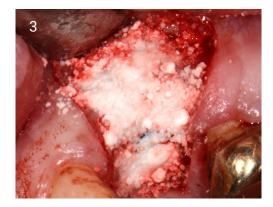

3. Grafted with EthOss®.

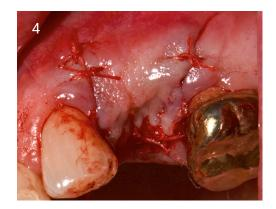

4. Sutured closed.

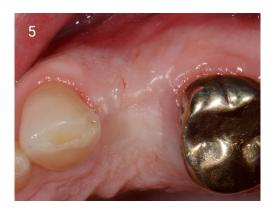

5. Healed site at 12 weeks.

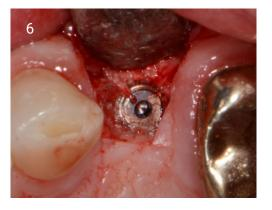

6. Raised flap to show new hard tissue.

## Ethoss Regeneration Ltd

8 Ryefield Court, Silsden, BD20 0DL, UK www.ethoss.dental • info@ethoss.dental

A biphasic matrix for true bone regeneration. Built in membrane function, high graft stability.



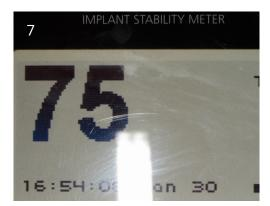

7. Osstell now 75 ISQ showing integration.

## UPPER LEFT 4 CASE STUDY

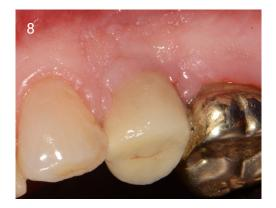

8. 2 years loaded.

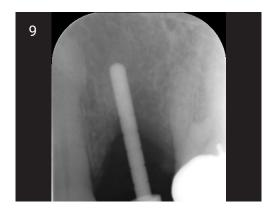

9. Pilot bur showing bone loss.

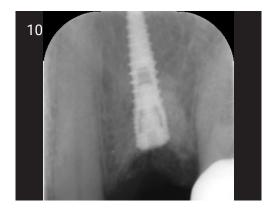

10. Implant placed and site grafted.

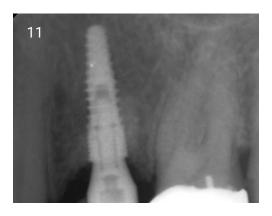

11. 12 weeks healed site loaded.

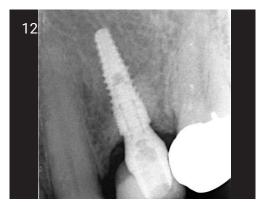

12. Loaded 2 years.

A biphasic matrix for true bone regeneration. Built in membrane function, high graft stability. **Ethoss Regeneration Ltd** 8 Ryefield Court, Silsden, BD20 0DL, UK www.ethoss.dental • info@ethoss.dental